

Chest X-ray General Procedures

- 1) Posterior/Anterior (PA) Chest X-ray
- 2) Lateral (LAT) Chest X-ray
- 3) Anterior/Posterior (AP) Chest X-ray

Click on screen to continue

Fig. 2



Fig. 3

Fig. 4



BEST AVAILABLE COPY

Fig. 5

Fig. 6



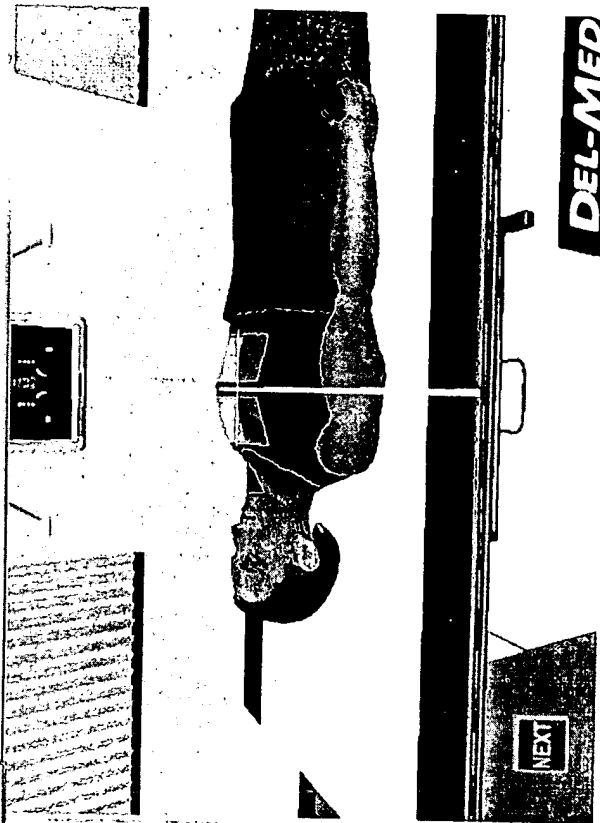

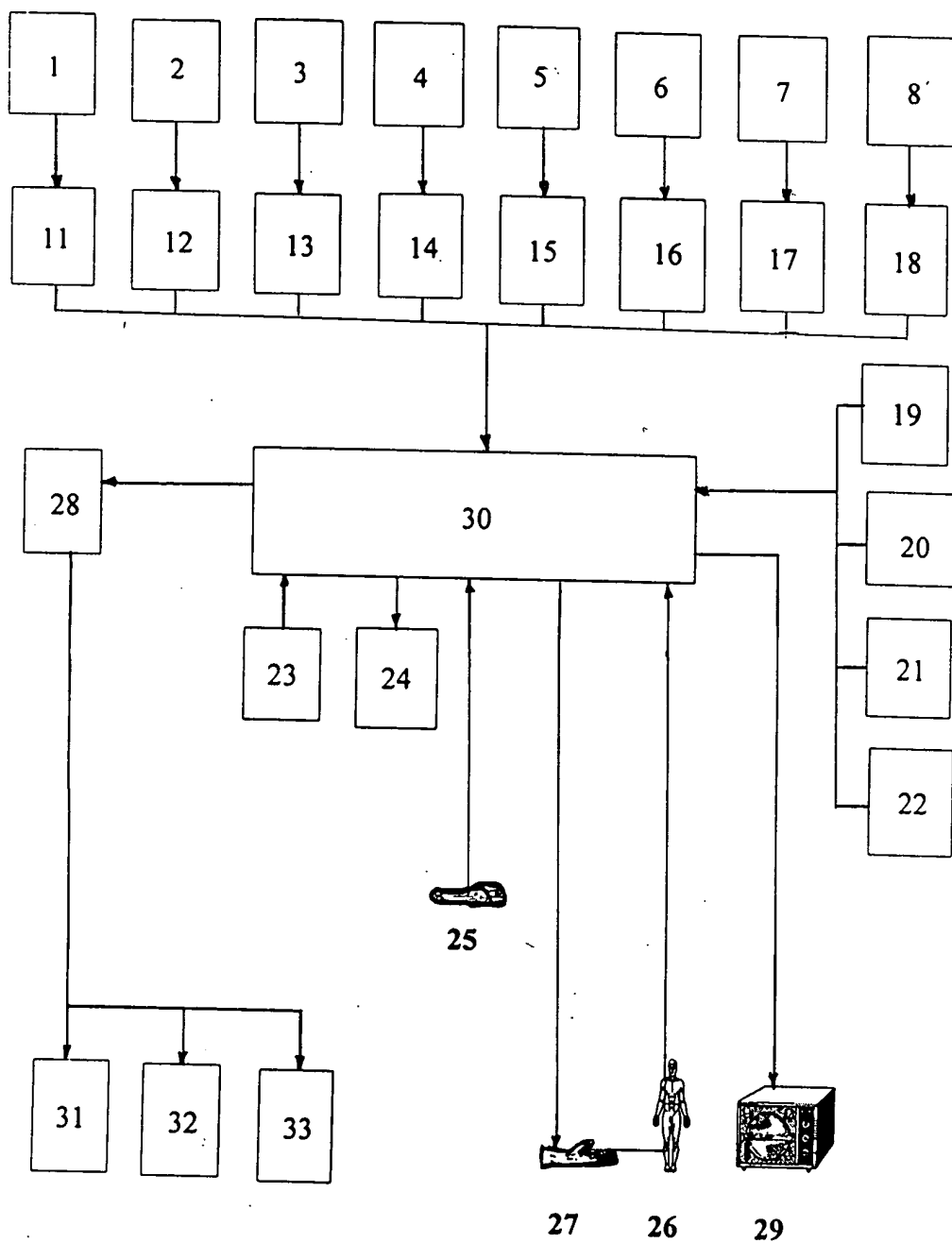

Fig. 7